Orthopedic Foundation for Animals

Preliminary Hip Dysplasia Evaluation Report



A Not-for-Prof Organization

JOYFUL SOUTHERN SPLENDOR registered name

GOLDEN RETRIEVER breed

film/test/lab #

606815341

tattoo/microchip/DNA profile

2437788

application number

03/07/2023 date of report

Veterinarian

KINGDOM ANIMAL HOSPITAL 824 E VILLA MARIA ROAD BRYAN TX 77802

> G.G. KELLER, DVM, MS, DACVR CHIEF OF VETERINARY SERVICES

SS30335403 registration no.

F

10/31/2021 date of birth

16

age at evaluation in months



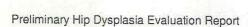

EXCELLENT HIP JOINT CONFORMATION	BORDERLINE HIP JOINT CONFORMATION		
superior hip joint conformation as compared with other individuals of the same breed and age	marginal hip joint conformation of indeterminal status with respect to hip dysplasia at this time Repeat study in six months		
GOOD HIP JOINT CONFORMATION	MILD HIP DYSPLASIA		
well formed hip joint conformation as compared with other individuals of the same breed and age	radiographic evidence of minor dysplastic changes of the hip joints		
FAIR HIP JOINT CONFORMATION	MODERATE HIP DYSPLASIA		
minor irregularities of the hip joint conformation as compared with other individuals of the same breed and age	well defined radiographic evidence of dysplast changes of the hip joints		
	SEVERE HIP DYSPLASIA		
	radiographic evidence of marked dysplastic changes of the hip joints		
RADIOGRAPHIC FINDINGS			
subluxation	unilateral pathology left right		
remodeling of femoral head/neck	transitional vertebra		
osteoarthritis/degenerative joint disease	spondylosis		
shallow acetabula	panosteitis		
acetabular rim/edge change			
MMIL			

Orthopedic Foundation for Animals

Preliminary Elbow Dysplasia Evaluation Report



A Not-for-Pro Organization

JOYFUL SOUTHERN SPLENDOR registered name

GOLDEN RETRIEVER

film/test/lab #

606815341

tattoo/microchip/DNA profile

2437788

application number

03/07/2023 date of report SS30335403 registration no.

F

10/31/2021 date of birth

16

age at evaluation in months

Veterinarian

KINGDOM ANIMAL HOSPITAL 824 E VILLA MARIA ROAD BRYAN TX 77802



Preliminary Elbow Dysplasia Evaluation Report

ELBOW JOINTS FLEXED LATERAL VIEW negative for elbow dysplasia	L_√_	R <u>√</u>	
ELBOW DYSPLASIA GRADE II GRADE III	L L L	R R R	P
RADIOGRAPHIC FINDINGS degenerative joint disease (DJD) ununited anconeal process (UAP) fragmented coronoid process (FCP) osteochondrosis	L L L L	R R R	

G.G. KELLER, DVM, MS, DACVR CHIEF OF VETERINARY SERVICES